A Unique Finding on Gallium-67 Scintigraphy

Widespread Fatal Skin Manifestations of Pseudomonas Sepsis

Yu-Chin Wu, MD, *† Te-Chun Hsieh, MD, *‡ Shung-Shung Sun, MD, *‡ Woei-Chung Lo, MD, § Kuo-Yang Yen, RT,*‡ and Chia-Hung Kao, MD*¶

Abstract: We report a case of a 25-year-old woman presented with neutropenic fever after chemotherapy for the relapse of acute biphenotypic leukemia. Gallium-67 scintigraphy for the detection of infectious foci demonstrated a unique pattern of numerous foci with intense and varying-sized radioactivity spreading throughout the body. The subsequent skin biopsy and culture proved Pseudomonas infection. Therefore, this unique image, in combination with clinical information, was compatible with cutaneous manifestations of Pseudomonas sepsis. Eventually, the patient died of uncontrolled systemic infection despite the aggressive antibiotic treatment. This case reminded clinicians and nuclear medicine physicians to notice the potentially fatal finding on gallium-67 scan.

Key Words: gallium scan, septic embolism, neutropenic fever, leukemia, Pseudomonas

(Clin Nucl Med 2011;36: e96-e97)

Received for publication November 10, 2010; revision accepted December 21, 2010.

From the *Department of Nuclear Medicine and PET Center, China Medical University Hospital, Taichung, Taiwan; †China Medical University, Taichung, Taiwan; †Department of Biomedical Imaging and Radiological Science, China Medical University, Taichung, Taiwan; §Division of Hematology and Oncology, Department of Internal Medicine, China Medical University Hospital, Taichung, Taiwan; and ¶School of Medicine, China Medical University, Taichung, Taiwan.

Reprints: Chia-Hung Kao, MD, and Te-Chun Hsieh, MD, Department of Nuclear Medicine and PET Center, China Medical University Hospital, No. 2, Yuh-Der Road, Taichung 404, Taiwan. E-mail: D10040@mail.cmuh.org.tw and maybepossiblyperhaps@gmail.com.

Copyright © 2011 by Lippincott Williams & Wilkins

ISSN: 0363-9762/11/3608-0096

REFERENCES

- 1. Chen SH, Yu KH, Lin TL, et al. Gallium scan-prompted skin biopsy revealed intravascular large B-cell lymphoma in a patient who presented with fever of unknown origin. Clin Nucl Med. 2009;34:318-320.
- 2. Wu YC, Hsieh TC, Sun SS, et al. Unexpected cloud-like lesion on gallium-67 scintigraphy: detection of subcutaneous abscess underneath the skin with normal appearance in a comatose patient in an intensive care setting. Am J Med Sci. 2009;338:388.
- 3. Acio ER, Balasubramanian N, Vieras F, et al. Gallium-67 localization in herpetic skin lesion. Clin Nucl Med. 1988;13:667-668.
- 4. Hsu CC, Huang YF, Chuang YW. Detection of an infected abdominal aortic aneurysm with three-phase bone scan and gallium-67 scan. Clin Nucl Med. 2008:33:305-307
- 5. Wu YC, Chang CH, Hsieh TC, et al. Unusual case with multiorgan galliumavid metastases of renal cell carcinoma. Am J Med Sci. 2010;339:275.
- 6. Kerr KG, Snelling AM. Pseudomonas aeruginosa: a formidable and everpresent adversary. J Hosp Infect. 2009;73:338-344.
- 7. Winters BD, Eberlein M, Leung J, et al. Long-term mortality and quality of life in sepsis: a systematic review. Crit Care Med. 2010;38:1276-1283.
- 8. Silvestre JF, Betlloch MI. Cutaneous manifestations due to Pseudomonas infection. Int J Dermatol. 1999;38:419-431.
- 9. Becker W, Meller J. The role of nuclear medicine in infection and inflammation. Lancet Infect Dis. 2001;1:326-333.
- 10. Palestro CJ. The current role of gallium imaging in infection. Semin Nucl Med. 1994;24:128-141.
- 11. Bleeker-Rovers CP, van der Meer JW, Oyen WJ. Fever of unknown origin. Semin Nucl Med. 2009;39:81-87.
- 12. Goldsmith SJ, Vallabhajosula S. Clinically proven radiopharmaceuticals for infection imaging: mechanisms and applications. Semin Nucl Med. 2009;39:

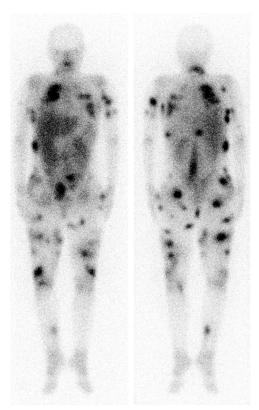

FIGURE 1. Whole-body gallium-67 scintigraphy. A 25-year-old woman presented with neutropenic fever after chemotherapy for the relapse of acute biphenotypic leukemia. She was treated empirically, but still had fever up to 39.5°C. Physical examination was unremarkable except her paleness and elevated body temperature. Laboratory investigation revealed pancytopenia (hemoglobin, 72 g/L [normal range, 120-160]; white blood cell count, 40/mL [normal range, 399-10,390]; platelet count, 14,000/mL [normal range, 130,000-400,000]). Blood culture result was positive for *Pseudomonas aeruginosa*. Chest x-ray showed marked infiltration within bilateral lower lung fields. Urinalysis was negative for any infection. Because the patient had no localizing signs or symptoms, she underwent Gallium-67 scintigraphy for the identification of infectious foci. 1-5 Gallium-67 scan demonstrated a unique pattern of numerous foci with intense and varying-sized radioactivity spreading throughout the body.

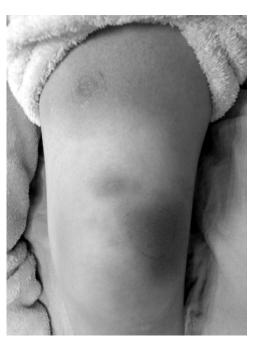

FIGURE 2. Left distal thigh/knee region of this patient. Varying-sized erythematous skin lesions developed in the trunk and extremities. Pathology of the skin lesion demonstrated subcutaneous fresh and hemorrhagic granulation tissue distributed in lobular pattern with evident erythrocyte extravasation, but no evidence of subcutaneous/dermal leukemic infiltration identified by myeloperoxidase, CD33, CD3, CD20, and TdT stains. Six days later, cultures taken from lesions over her left thigh showed groth of P. aeruginosa. Therefore, the diagnosis of cutaneous manifestations of *Pseudomonas* sepsis was made. Two weeks after her presences of cutaneous septic emboli, the patient died of uncontrolled systemic infection despite aggressive antibiotic treatment. P. aeruginosa is one of the most common opportunistic nosocomial pathogens, which mainly affects immunocompromised patients in hospitals and results in high morbidity/mortality.^{6,7} Furthermore, *P.* aeruginosa infection is increasing because of antimicrobial selection pressures, the wide use of immunosuppressive treatments, the higher survival rate of immunocompromised patients, endemic hospital reservoirs, invasive procedures that allow the organism to penetrate the host, and changes in lifestyle (saunas, jacuzzis, contact lenses, etc).^{6,8} The presence of multiple cutaneous lesions, a delay in diagnosis and treatment, and the existence of severe neutropenia imply an unfavorable course.8 Gallium-67 scintigraphy permits whole-body imaging and provides information on pathophysiological and pathobiochemical processes. The precise mechanism in normal and pathologic tissues is not completely understood. 10 Generally, it is widely accepted that the iron analog gallium binds to circulating transferrin receptors (CD71), and the gallium-transferrin complex extravasates at the inflamed/infected site. Then, gallium is transferred to lactoferrin (excreted by leukocytes) and siderophores (produced by microorganisms growing in a low-iron environment).^{9,11,12} Because of the multifactorial mechanism of gallium-67 uptake, gallium-67 scintigraphy may be useful in a neutropenic/pancytopenic patient. This case with cutaneous manifestations of Pseudomonas sepsis reminded clinician and nuclear medicine physician to notice the potentially fatal finding on gallium-67 scintigraphy.